RESEARCH ARTICLE





Cytological diagnosis of thyroid nodules in Hashimoto thyroiditis in elderly patients

Alessia Caleo¹, Elena Vigliar², Mario Vitale¹, Vincenzo Di Crescenzo¹, Mariapia Cinelli⁴, Chiara Carlomagno³, Alfredo Garzi¹, Pio Zeppa^{1*}

From 26th National Congress of the Italian Society of Geriatric Surgery Naples, Italy. 19-22 June 2013

Abstract

Background: Long standing Hashimoto Thyroiditis (HT) causes shrinking and atrophy of the thyroid, but may also lead to diffuse enlargement of the gland and/or formation of nodules. These nodules should be differentiated from papillary thyroid carcinoma (PTC) and primary thyroidal non-Hodgkin lymphoma (PTL), which are possible complications of HT, and require pre-surgical diagnoses and different treatments.

This study focuses on the role of fine-needle cytology (FNC) in the clinical surveillance and pre-surgical diagnosis of HT with diffuse and nodular enlargement of the gland in elderly patients.

Methods: Thirty-four elderly patients (\geq 65 yrs) with HT and diffuse or nodular enlargement of the thyroid underwent ultrasound (US)-guided FNC. Smears were routinely stained and evaluated; additional passes were used for flow cytometry (FC) assessment of lymphoid infiltrate in 6 cases.

Results: The cytological diagnosis was HT in 12 cases with prevalence of Hurtle cells in 2 cases, PTC in 1 case and PTL in 2 cases. FC assessed the reactive, non-lymphomatous nature of the lymphoid infiltrate in 5 cases and demonstrated light chain restriction, hence the lymphomatous nature of the lymphoid infiltrate in 2 cases of PTL.

Conclusions: FNC plays a key role in the clinical surveillance and pre-surgical diagnosis of diffuse enlargement and nodular presentation of HT in elderly patients. FNC can correctly diagnose HT, PTC and PTL indicating the need for surgery and its extension in suspicious or neoplastic cases, leaving other cases to the medical treatment and clinical surveillance.

Introduction

Hashimoto Thyroiditis (HT) is the most common autoimmune disease; the typical clinical presentation is a painless diffuse enlargement of the thyroid, with high serum thyroid autoantibodies [1,2]. HT is characterized by the progressive loss of follicular cells and their concomitant replacement by a lymphoid infiltrate (TLI) with the formation of germinal centers and fibrosis[1-3]. HT patients have high levels of serum thyroid autoantibodies which include antithyroid peroxidase (anti-TPO), antithyroglobulin (anti-Tg), whereas a percentage of patients (10-15%) may be antibody negative. An increase in the serum thyroid stimulating hormone (TSH), in any

* Correspondence: pzeppa@unisa.it

¹Department of Medicine and Surgery, University of Salerno, Italy Full list of author information is available at the end of the article phase of the disease, heralds incipient hypothyroidism [3]. Lymphoid infiltrate in HT release in situ a number of factors, including cytokines, that increase the intracellular generation of reactive oxygen species (ROS). ROS have important cellular and tissue effects and are responsible for senescence, cancer and other age-related diseases [4-6]. Over time, the gland progressively shrinks causing almost complete atrophy but, in many patients and/or in different phases of the disease, there is a symmetrical or asymmetrical enlargement of the gland with nodule formation [7,8]. Indeed, US presentation of HT varies significantly, ranging from a normal thyroid parenchyma imaging to diffuse homogeneous enlargement or atrophy, up to uninodular or multinodular presentation in +/-50% of cases [7,8]. Nodule US appearance is also extremely variable: nodules may be hypo or hyper



© 2013 Caleo et al; licensee BioMed Central Ltd. This is an open access article distributed under the terms of the Creative Commons Attribution License (http://creativecommons.org/licenses/by/2.0), which permits unrestricted use, distribution, and reproduction in any medium, provided the original work is properly cited.

echoic, can have calcifications (micro and scattered, macro or eggshell calcifications), and may also show a hypoechoic halo [7,8]. With reference to the clinical behavior, possible HT complications include papillary carcinoma (PTC) [9-11] and, rarely, primary non-Hodgkin lymphoma (PTL) [3,12-14], in addition to hypothyroidism [1,15,16]; therefore a direct evaluation of diffuse or nodular thyroid enlargement in case of HT may be needed. The clinical appearance of thyroid cancer is that of a nodules, some time representing a challenging diagnostic dilemma with thyroid or unusual extrathyroidal masses [17,18]. Fine-needle cytology (FNC) is widely used in the diagnosis of thyroid nodules [18-20], and the application of molecular techniques to FNC has dramatically increased its sensitivity [3,21-29], including in cases of HT with diffuse or nodular enlargement [3]. An effective FNC diagnosis avoids useless diagnostic surgery or leads to the proper surgical treatment, when needed [30][18]. These advantages are enhanced in the case of HT which does not require surgical treatment, especially in elderly patients in which any surgery is generally more burdensome, complex and expensive than younger patients [31,32]. The aim of this study is to assess the role of FNC in the clinical surveillance and pre-surgical diagnosis of thyroidal diffuse enlargement and HT nodules in elderly patients.

Materials and methods

Between January 2010 and December 2012, 1.256 patients with thyroidal nodules or diffuse swelling underwent FNC in the outpatient clinics of the Azienda Ospedaliera Universitaria, University of Salerno. Before FNC, patients were informed of the diagnostic procedure and related risks; informed consent was obtained from all patients for the performance of FNC, diagnostic procedures and the scientific use of biological material. Sixty patients were diagnosed with HT or suspected HT because of the clinical, serologic, and/or ultrasound (US) presentation. Clinical signs and symptoms included swollen thyroid gland, with or without discrete nodules and, rarely, mild fever. US examination generally showed poorly defined hypoechoic areas, thin fibrous strands with diffuse hypervascular pattern or diffuse glandular enlargement with scattered nodules. Clinical, serological and US data were available for all patients and FNC produced a sufficient amount of cells to prepare adequate cytological smears and perform ancillary techniques, when needed. Whereas the definition of elderly is related to the pathophysiology of aging [31-33], the criteria of eligibility in the present study considered elderly patients those older than 65 years [34], therefore we enrolled 14 patients (13 women and 1 man; age range 65-73 years). All patients showed palpable nodular or diffuse enlargement of the thyroid, some of them received previous pharmacologic treatments for thyroid pathologies and, according to the US pattern, they were classified as "nodular" in 12 cases and "diffuse" in 2 cases. Serologic assessment for TSH, free triiodothyronine (FT3), free thyroxine (FT4), thyroglobulin antibodies and thyroid peroxidase antibodies (TPO-AB) was performed in all cases. The median values were as follows: TSH: 2.8 U/L (range, 0.9- 16.1 U/L); free triiodothyronine (FT3): 3.4 pg/mL (range, 2.9-4.0 pg/mL); free thyroxine (FT4): 12.1 pg/mL (range, 8.0-14.3 pg/mL); thyroglobulin antibodies (Tg-AB): 212 U/L (range, 86-1240 U/L); and thyroid peroxidase antibodies (TPO-AB): 89 (range, 48-612 U/L).

Fine-needle cytology

The diagnostic procedure and related risks were first discussed with the patients, who were also informed that 1 or 2 supplementary passes might have been needed, and their informed consent was obtained. FNC was performed under US control, as previously described [35,36], and 2 or more smears were prepared according to the amount of material obtained. In 20 cases, a rapid on site evaluation (ROSE) on Diff-Quik stained smears was performed as described elsewhere [36]. In 8 cases showing scanty cellular material, the procedure was repeated immediately or after a week, when ROSE was not performed. On the basis of the ROSE evaluation, a second pass was used in 6 cases to prepare additional smears and/or cell suspension for flow cytometry (FC) assessment of the lymphoid cell populations, as previously described [37-39]. According to the standard cytologic criteria [40], the diagnosis of HT was made on the basis of a lymphoid cell infiltrate, the presence of stretched lymphocytes, and multinucleated giant cells, if any. Follicular cells and Hurthle cells had to be present in variable numbers and were re-evaluated according to the current diagnostic criteria. FC data were interpreted accordingly [3] in this specific clinical and anatomical setting. With regard to the light chain evaluation for clonal assessment of lymphoid cell populations, a percentage of the gated cells showing κ/λ unbalance $\leq 20\%$ of the gated cells was considered as an evidence of clonality [3,41]. FC assessment was used to perform the final diagnosis and was included in the cytological reports. All the cytological diagnoses were confirmed by the clinical, serologic, and US follow-up in case of HT and by histological examination in 2 cases cytologically diagnosed as PTC (case 1) and PTL (case 2), respectively.

Results

The cytological diagnosis was typical HT in 10 cases, HT with prevalence of Hurthle cells in 2 cases, PTC in 1 case and PTL in 1 case. Typical HT showed different cytological patterns due to the prevalence of lymphoid cells or follicular and Hurthle cells. Those with prevalence of lymphoid cells were characterized by small lymphocytes, either isolated or intermingled with histiocytes, occasional plasma cells, and stretched lymphocytes. This pattern was referred as "lymphocytic" (6 cases) (Figure 1). In addition to the small lymphocyte and plasma cell population, a second cell population was observed, having larger lymphocytes and germinal center lymphoid cells. These cells gave the smear a lymph node appearance, referred to as "lymph node-like" pattern (Figure 2) (4 cases). In these cases, a differential diagnosis with a possible Non-Hodgkin Lymphoma (NHL) was taken into account and FC data confirmed the reactive, non lymphomatous nature of the lymphoid infiltrate. Conversely,

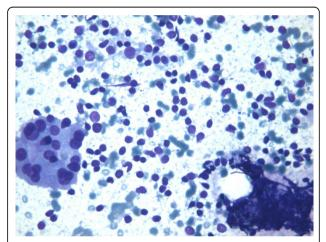

Figure 1 Lymphoid cells were characterized by small lymphocytes, either isolated or intermingled with histiocytes, occasional plasma cells, and stretched lymphocytes; this pattern was referred as "lymphocytic" (Original magnification \times 40).

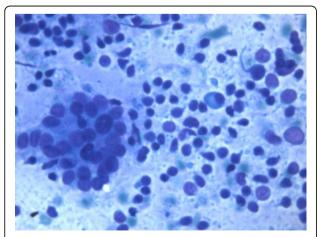

Figure 2 Cells gave the smear a lymph node appearance, referred to as "lymph node-like" pattern (Original magnification \times 40).

Page 3 of 5

FC demonstrated the clonal lymphomatous nature of the lymphoid infiltrate in 2 PTL cases. In 2 cases, the prevalence of follicular cells and Hurthle cells was observed. In these cases a differential diagnosis with Hurthle cell neoplasm was taken into account; nonetheless the polymorphism of the cells, the concomitant presence of lymphoid infiltrate and stretched lymphocytes supported the diagnosis of HT. As for the neoplastic nodules, 2 cases were diagnosed as PTL and 1 case as PTC on the basis of cytological and FC data. PTL cases underwent systemic screening and positron emission tomography (PET) which assessed that thyroid was the only organ involved; therefore, patients underwent hemithyroidectomy. The histological examination confirmed the diagnosis of mucosa-associated lymphoid tissue (MALT) and diffuse large B-cell lymphoma (DLBCL). The patient who received the diagnosis of PTC underwent total thyroidectomy and radio metabolic therapy, being the cytological diagnosis confirmed by histology. All PTL and PTC patients are alive without signs of disease.

Discussion

HT clinical presentation reflects the pathological modifications of the gland over time. After an initial diffuse swelling, the gland undergoes progressive loss of thyroid follicular cells and replacement by lymphocytes, with the formation of germinal centres and fibrosis. Apoptosis is considered to be the main pathogenetic mechanism of follicular cell destruction; a predominantly Th1-mediated immune activity may promote apoptosis of thyroid follicular cells, leading to thyroid cell destruction and HT [42], although a direct cytotoxic mechanism is also possible [43]. The gland is then colonized by B lymphocytes, which participate in the autoimmune process by inducing the formation of autoantibodies and lymphoid follicles. At the same time, the gland generally shrinks and becomes atrophic. There is no evidence about the involvement of bone marrow-derived non-haematopoietic cell types, such as endothelial progenitor cells, which have instead been associated to the pathogenesis of numerous malignancies [44-46]. Hyperplastic foci of follicular cells, accumulation of lymphoid cells, germinal centre structures and fibrosis may cause symmetrical or nodular enlargement of the gland. Complications of long standing HT include hypothyroidism and, more rarely, PTC or PTL. Despite being extremely rare, the association between HT and thyroid lymphoma has been assessed [47,48]; on the other side, the relationship between HT and PTC has been widely debated and it is still controversial [10]. Indeed, epidemiological studies highlight the coexistence of HT in 10 - 35 % of PTC patients [10,47,49]. Numerous mechanisms have been proposed to explain this association, including the expression of the RET/PTC1 and RET/ PTC3 oncogenes in Hashimoto's patients [50], as well as

the coexistence of similar immunohistochemical patterns, microscopic features and molecular rearrangement of the RET/PTC gene [49,51]. The clinical management of thyroid nodules, with or without HT, mainly depends on clinical data, US and FNC, the latter being the gold standard for the pre-surgical diagnosis of thyroidal nodules [40]. Despite the highest incidence of nodular thyroidal pathologies, more than 90% of the thyroid nodules are benign; therefore, FNC plays the key role to exclude surgical treatment of non-tumoral nodules. On the contrary, FNC may indicate the need for lobectomy or thyroidectomy for the neoplastic ones, on the basis of its results [18]. In this perspective, FNC plays a relevant role in the management of elderly patients in which surgical treatments are less tolerated and have additional difficulties in comparison to younger patients [32,52]. As far as HT is concerned, clinical serological and US control are sufficient for the diagnosis and clinical management in most of the cases. When HT shows nodules, masses or swelling at clinical and US evaluation, a possible neoplastic complication has to be ruled out. In these cases, FNC allows to assess the benign inflammatory nature and to exclude possible neoplastic complications. In case of cytological benign results, the indication for medical or surgical treatment is then left to the clinical and US evaluation. In case of tumoral nodules, FNC not only indicates the need for surgical treatment, but it can also be useful to draw up the following diagnostic procedures, surgery extension and possible additional treatments. In the present study, FNC proved to be a reliable diagnostic tool to confirm the clinical-cytological diagnosis of HT in its diffuse or nodular presentation. It allowed the correct medical treatment and avoided the surgical removal of nodules that would not have been properly diagnosed. Indeed, FNC correctly identified PTCs and PTLs, indicating the need and the extension of therapeutic surgical treatment.

Conclusions

FNC has a definite role in the clinical surveillance and presurgical diagnosis of thyroidal diffuse enlargement and nodular presentation of HT; it can be conveniently used in elderly patients. FNC can also indicate the need for surgery and its extension in selected cases, as well as the need for medical treatments and clinical surveillance in others.

Competing interests

The authors declare that they have no competing interests.

Authors' contributions

PZ, MV: conception and design, interpretation of data, AC, EV, VDS, MV, AG, VDC, MPC: acquisition of data, drafting the manuscript, PZ, MV: critical revision, given final approval of the version to be published.

Authors' information

AC = Assistant of Pathology at University of Salerno

EV = Assistant of Pathology at University of Naples "Federico II"

MV = Associate Professor of Endocrinology at University of Salerno VDC = Aggregate Professor of Thoracic Surgery at University of Salerno MC = Aggregate Professor of Anatomy, University of Naples "Federico II" CC = Aggregate Professor of Oncology, University of Naples "Federico II" AG = Aggregate Professor of Pediatric Surgery at University of Salerno PZ = Associate Professor of Pathology at University of Salerno

Declarations

Funding for this article has come from personal funds. This article has been published as part of *BMC Surgery* Volume 13 Supplement 2, 2013: Proceedings from the 26th National Congress of the Italian Society of Geriatric Surgery. The full contents of the supplement are available online at http://www.biomedcentral.com/bmcsurg/supplements/13/S2

Authors' details

¹Department of Medicine and Surgery, University of Salerno, Italy. ²Departments of Biomorphological and Functional Sciences, University of Naples "Federico II", Italy. ³Clinical Medicine and Surgery, University of Naples "Federico II" Italy. ⁴Public Health, University of Naples "Federico II", Italy.

Published: 8 October 2013

References

- Weetman AP: Autoimmune thyroid disease: propagation and progression. Eur J Endocrinol 2003, 148(1):1-9.
- Larsen PR, Ingbar SH: The thyroid gland. Philadelphia: Saunders, W.B., 8 1992.
 Zeppa P, Cozzolino I, Peluso AL, Troncone G, Lucariello A, Picardi M,
- Carella C, Pane F, Vetrani A, Palombini L: Cytologic, flow cytometry, and molecular assessment of lymphoid infiltrate in fine-needle cytology samples of Hashimoto thyroiditis. *Cancer* 2009, **117**(3):174-184.
- Testa D, Guerra G, Marcuccio G, Landolfo PG, Motta G: Oxidative stress in chronic otitis media with effusion. Acta oto-laryngologica 2012, 132(8):834-837.
- Cattaneo F, Iaccio A, Guerra G, Montagnani S, Ammendola R: NADPHoxidase-dependent reactive oxygen species mediate EGFR transactivation by FPRL1 in WKYMVm-stimulated human lung cancer cells. Free radical biology and medicine 2011, 51(6):1126-1136.
- Conti V, Russomanno G, Corbi G, Guerra G, Grasso C, Filippelli W, Paribello V, Ferrara N, Filippelli A: Aerobic training workload affects human endothelial cells redox homeostasis. *Medicine and science in sports* and exercise 2013, 45(4):644-653.
- Anderson L, Middleton WD, Teefey SA, Reading CC, Langer JE, Desser T, Szabunio MM, Hildebolt CF, Mandel SJ, Cronan JJ: Hashimoto thyroiditis: Part 1, sonographic analysis of the nodular form of Hashimoto thyroiditis. AJR Am J Roentgenol 195(1):208-215.
- Anderson L, Middleton WD, Teefey SA, Reading CC, Langer JE, Desser T, Szabunio MM, Mandel SJ, Hildebolt CF, Cronan JJ: Hashimoto thyroiditis: Part 2, sonographic analysis of benign and malignant nodules in patients with diffuse Hashimoto thyroiditis. *AJR Am J Roentgenol* 195(1):216-222.
- 9. Liu LH, Bakhos R, Wojcik EM: Concomitant papillary thyroid carcinoma and Hashimoto's thyroiditis. *Semin Diagn Pathol* 2001, **18(2)**:99-103.
- Lee JH, Kim Y, Choi JW, Kim YS: The association between papillary thyroid carcinoma and histologically proven Hashimoto's thyroiditis: a metaanalysis. Eur J Endocrinol 168(3):343-349.
- Zeppa P, Benincasa G, Lucariello A, Palombini L: Association of different pathologic processes of the thyroid gland in fine needle aspiration samples. Acta Cytol 2001, 45(3):347-352.
- Kossev P, Livolsi V: Lymphoid lesions of the thyroid: review in light of the revised European-American lymphoma classification and upcoming World Health Organization classification. *Thyroid* 1999, 9(12):1273-1280.
- Thieblemont C, Mayer A, Dumontet C, Barbier Y, Callet-Bauchu E, Felman P, Berger F, Ducottet X, Martin C, Salles G, et al: Primary thyroid lymphoma is a heterogeneous disease. J Clin Endocrinol Metab 2002, 87(1):105-111.
- Alzouebi M, Goepel JR, Horsman JM, Hancock BW: Primary thyroid lymphoma: the 40 year experience of a UK lymphoma treatment centre. Int J Oncol 40(6):2075-2080.
- 15. Larsen PR, Berry MJ: Type I iodothyronine deiodinase: unexpected complexities in a simple deiodination reaction. *Thyroid* 1994, **4(3)**:357-362.
- 16. Zeppa P, Marino G, Lepore M, Troncone G, Lupoli GA, Biondi B, Picardi M, Pane F, Vetrani A, Palombini L: Flow cytometry phenotypization of

thyroidal lymphoid infiltrate and functional status in Hashimoto's thyroiditis. Anal Quant Cytol Histol 2006, **28(3)**:148-156.

- Soscia A, Guerra G, Cinelli MP, Testa D, Galli V, Macchi V, De Caro R: Parapharyngeal ectopic thyroid: the possible persistence of the lateral thyroid anlage. Clinical case report. Surg Radiol Anat 2004, 26(4):338-343.
- Cooper DS, Doherty GM, Haugen BR, Kloos RT, Lee SL, Mandel SJ, Mazzaferri EL, McIver B, Pacini F, Schlumberger M, et al: Revised American Thyroid Association management guidelines for patients with thyroid nodules and differentiated thyroid cancer. *Thyroid* 2009, 19(11):1167-1214.
- Bellevicine C, Cozzolino I, Malapelle U, Zeppa P, Troncone G: Cytological and molecular features of papillary thyroid carcinoma with prominent hobnail features: a case report. Acta Cytol 2012, 56(5):560-564.
- 20. Vitale M: SEREX: a promising approach for identification of thyroid cancer serological biomarkers. *Clin Endocrinol (Oxf)* 2013.
- Guerra A, Marotta V, Deandrea M, Motta M, Limone PP, Caleo A, Zeppa P, Esposito S, Fulciniti F, Vitale M: BRAF (V600E) associates with cytoplasmatic localization of p27kip1 and higher cytokeratin 19 expression in papillary thyroid carcinoma. *Endocrine* 2012.
- Marotta V, Guerra A, Sapio MR, Vitale M: RET/PTC rearrangement in benign and malignant thyroid diseases: a clinical standpoint. *Eur J Endocrinol* 2011, 165(4):499-507.
- Guerra A, Di Stasi V, Zeppa P, Faggiano A, Marotta V, Vitale M: BRAF (V600E) assessment by pyrosequencing in fine needle aspirates of thyroid nodules with concurrent Hashimoto's thyroiditis is a reliable assay. Endocrine 2013.
- Hodak SP, Rosenthal DS: Information for clinicians: commercially available molecular diagnosis testing in the evaluation of thyroid nodule fineneedle aspiration specimens. *Thyroid* 23(2):131-134.
- 25. Kim MI, Alexander EK: Diagnostic use of molecular markers in the evaluation of thyroid nodules. *Endocr Pract* **18(5)**:796-802.
- Alexander EK, Kennedy GC, Baloch ZW, Cibas ES, Chudova D, Diggans J, Friedman L, Kloos RT, LiVolsi VA, Mandel SJ, et al: Preoperative diagnosis of benign thyroid nodules with indeterminate cytology. N Engl J Med 367(8):705-715.
- Petruzziello F, Zeppa P, Ciancia G, Cozzolino I, Fernandez LS, Cervasio M, Musto P, D'Auria F, Vita G, Morabito F, et al: Cytological and histological detection of amyloid deposits in bone marrow of patients affected by multiple myeloma. *Leuk Lymphoma* 2011, 52(12):2304-2307.
- Sapio MR, Guerra A, Marotta V, Campanile E, Formisano R, Deandrea M, Motta M, Limone PP, Fenzi G, Rossi G, *et al*: High growth rate of benign thyroid nodules bearing RET/PTC rearrangements. J Clin Endocrinol Metab 2011, 96(6):E916-919.
- Guerra A, Sapio MR, Marotta V, Campanile E, Rossi S, Forno I, Fugazzola L, Budillon A, Moccia T, Fenzi G, et al: The Primary Occurrence of BRAFV600E Is a Rare Clonal Event in Papillary Thyroid Carcinoma. J Clin Endocrinol Metab 2012, 97(2):517-524.
- Stanzione B, Cozzolino I, Arpino G, Vigliar E, Virginia SF, Zeppa P: Multiple metachronus proliferative fasciitis occurring in different anatomic regions: a case report and review of the literature. *Pathol Res Pract* 2012, 208(2):126-130.
- Repetto L, Venturino A, Fratino L, Serraino D, Troisi G, Gianni W, Pietropaolo M: Geriatric oncology: a clinical approach to the older patient with cancer. Eur J Cancer 2003, 39(7):870-880.
- Passler C, Avanessian R, Kaczirek K, Prager G, Scheuba C, Niederle B: Thyroid surgery in the geriatric patient. Arch Surg 2002, 137(11): 1243-1248.
- Gervasi R, Orlando G, Lerose MA, Amato B, Docimo G, Zeppa P, Puzziello A: Thyroid surgery in geriatric patients: a literature review. *BMC Surg* 12(Suppl 1):S16.
- 34. Orimo H: Reviewing the definition of elderly. *Nihon Ronen Igakkai Zasshi* 2006, **43(1)**:27-34.
- D'Antonio A, Baldi C, Memoli D, Caleo A, Rosamilio R, Zeppa P: Fine needle aspiration biopsy of intraparotid spindle cell lipoma: a case report. *Diagn Cytopathol* 2013, 41(2):171-173.
- Zeppa P, Varone V, Cozzolino I, Salvatore D, Vetrani A, Palombini L: Fine needle cytology and flow cytometry of ectopic cervical thymoma: a case report. Acta Cytol 2010, 54(5 Suppl):998-1002.
- Cozzolino I, Vigliar E, Sosa Fernandez LV, Selleri C, Pepe S, Vitale M, Triggiani M, Zeppa P: Non lymphomatous clonal B-Cell populations in enlarged lymph nodes in acquired immunodeficiency syndrome. *Infez Med* 2012, 20(Suppl 2):35-42.

- Cipullo C, Amato B, Vigliar E, Di Crescenzo V, Zeppa P: Lymph node fine needle cytology in the diagnosis of infectious diseases and reactive unspecific processes. *Infez Med* 2012, 20(Suppl 3):30-33.
- Cozzolino I, Nappa S, Picardi M, De Renzo A, Troncone G, Palombini L, Zeppa P: Clonal B-cell population in a reactive lymph node in acquired immunodeficiency syndrome. *Diagn Cytopathol* 2009, 37(12):910-914.
- Kini SR: Thyroid Cytopathology: A Text and Atlas. Lippincott Williams & Wilkins; 2008.
- Cipullo C, Amato B, Vigliar E, Di Crescenzo V, Zeppa P: Lymph node fine needle cytology in the diagnosis of infectious diseases and reactive unspecific processes. *Infez Med* 20(Suppl 3):30-33.
- Mirakian R, Nye K, Palazzo FF, Goode AW, Hammond LJ: Methods for detecting apoptosis in thyroid diseases. J Immunol Methods 2002, 265(12):161-175.
- Watanabe M, Yamamoto N, Maruoka H, Tamai H, Matsuzuka F, Miyauchi A, Iwatani Y: Independent involvement of CD8+ CD25+ cells and thyroid autoantibodies in disease severity of Hashimoto's disease. *Thyroid* 2002, 12(9):801-808.
- Moccia F, Bonetti E, Dragoni S, Fontana J, Lodola F, Berra Romani R, Laforenza U, Rosti V, Tanzi F: Hematopoietic progenitor and stem cells circulate by surfing on intracellular Ca2+ waves: A novel target for cell-based therapy and anti-cancer treatment? Curr Signal Transd T 2012, 7(7):161-176.
- Moccia F, Dragoni S, Lodola F, Bonetti E, Bottino C, Guerra G, Laforenza U, Rosti V, Tanzi F: Store-dependent Ca(2+) entry in endothelial progenitor cells as a perspective tool to enhance cell-based therapy and adverse tumour vascularization. *Curr Med Chem* 2012, 19(34):5802-5818.
- Dragoni S, Laforenza U, Bonetti E, Lodola F, Bottino C, Guerra G, Borghesi A, Stronati M, Rosti V, Tanzi F, Moccia F: Canonical Transient Receptor Potential 3 channel triggers VEGF-induced intracellular ca2+ oscillations in endothelial progenitor cells isolated from umbilical cord blood. Stem Cells and Development 2013, 22(19):2561-2580.
- Jankovic B, Le KT, Hershman JM: Clinical Review: Hashimoto's thyroiditis and papillary thyroid carcinoma: is there a correlation? J Clin Endocrinol Metab 98(2):474-482.
- 48. Moshynska OV, Saxena A: Clonal relationship between Hashimoto thyroiditis and thyroid lymphoma. *J Clin Pathol* 2008, 61(4):438-444.
- 49. Arif S, Blanes A, Diaz-Cano SJ: Hashimoto's thyroiditis shares features with early papillary thyroid carcinoma. *Histopathology* 2002, **41(4)**:357-362.
- Wirtschafter A, Schmidt R, Rosen D, Kundu N, Santoro M, Fusco A, Multhaupt H, Atkins JP, Rosen MR, Keane WM, *et al*: Expression of the RET/ PTC fusion gene as a marker for papillary carcinoma in Hashimoto's thyroiditis. *Laryngoscope* 1997, 107(1):95-100.
- Unger P, Ewart M, Wang BY, Gan L, Kohtz DS, Burstein DE: Expression of p63 in papillary thyroid carcinoma and in Hashimoto's thyroiditis: a pathobiologic link? *Hum Pathol* 2003, 34(8):764-769.
- Gervasi R, Orlando G, Lerose MA, Amato B, Docimo G, Zeppa P, Puzziello A: Thyroid surgery in geriatric patients: a literature review. *BMC Surg* 2012, 12(Suppl 1):S16.

doi:10.1186/1471-2482-13-S2-S41

Cite this article as: Caleo *et al.*: **Cytological diagnosis of thyroid nodules in Hashimoto thyroiditis in elderly patients.** *BMC Surgery* 2013 **13**(Suppl 2):S41.

Submit your next manuscript to BioMed Central and take full advantage of:

- Convenient online submission
- Thorough peer review
- No space constraints or color figure charges
- Immediate publication on acceptance
- Inclusion in PubMed, CAS, Scopus and Google Scholar
- Research which is freely available for redistribution

) BioMed Central

Submit your manuscript at www.biomedcentral.com/submit