Technical advance

Open Access

How we do it: a method of neck dissection for histopathological analysis

Tahwinder Upile^{*1,2,3,4}, Waseem Jerjes^{4,5,6}, Seyed Ahmad Reza Nouraei², Sandeep Singh¹, Peter Clarke², Peter Rhys-Evans⁷, Colin Hopper^{4,5,6}, David Howard², Anthony Wright³, Holger Sudhoff⁸, Cyril Fisher⁹ and Ann Sandison¹⁰

Address: ¹The Ear Institute, University College London, London, UK, ²Department of Head & Neck Surgery, Charing Cross Hospital, UK, ³Department of Head & Neck Surgery, The Professorial Unit, The Royal National Throat, Nose and Ear Hospital, London, UK, ⁴Oral & Maxillofacial Surgery/Head & Neck Unit, University College London Hospital, London, UK, ⁵Department of Surgery, Royal Free & University College Medical School, London, UK, ⁶Unit of Oral & Maxillofacial Surgery, Division of Maxillofacial, Diagnostic, Medical and Surgical Sciences, UCL Eastman Dental Institute, London, UK, ⁷Department of Head & Neck Surgery, The Royal Marsden Hospital, London, UK, ⁸Department of Otorhinolaryngology, University of Bochum, Germany, ⁹Department of Histopathology, The Royal Marsden Hospital, London, UK and ¹⁰Department of Pathology, Charing Cross Hospital, London, UK

Email: Tahwinder Upile* - mrtupile@yahoo.com; Waseem Jerjes - waseem_wk1@yahoo.co.uk; Seyed Ahmad Reza Nouraei - reza.nouraei@gmail.com; Sandeep Singh - sandeepupile@yahoo.com; Peter Clarke - pmclarke@hhnt.org.uk; Peter Rhys-Evans - peter.rhys-evans@rmh.nthames.nhs.uk; Colin Hopper - c.hopper@ucl.ac.uk; David Howard - mrtupile@yahoo.com; Anthony Wright - anthony.wright@ucl.ac.uk; Holger Sudhoff - holger.sudhoff@rub.de; Cyril Fisher - cfisher@icr.ac.uk; Ann Sandison - asandison@hhnt.nhs.uk

* Corresponding author

Published: 31 October 2007

BMC Surgery 2007, 7:21 doi:10.1186/1471-2482-7-21

This article is available from: http://www.biomedcentral.com/1471-2482/7/21

© 2007 Upile et al; licensee BioMed Central Ltd.

This is an Open Access article distributed under the terms of the Creative Commons Attribution License (<u>http://creativecommons.org/licenses/by/2.0</u>), which permits unrestricted use, distribution, and reproduction in any medium, provided the original work is properly cited.

Received: 25 June 2007 Accepted: 31 October 2007

Abstract

Background: Dissection of the lymphatic structures in the neck is an integral part of the management of many head and neck cancers.

We describe a technique of surgical dissection, preparing the tissue for more precise histological analysis while also reducing operative time and complexity.

Methods: When dissected, each level is excised between lymph nodes groups and put into a separate pot of formalin taking care to avoid rupture of any obvious pathological nodes.

Results: This makes for a simpler dissection as the surgeon progresses, as a larger more cumbersome specimen is avoided and manipulation of involved nodes is actually reduced with a reduced risk of tumour spillage.

Conclusion: We feel that our technique provides several advantages for the histopathologist as well as the surgeon. As the dissection of the specimen into the relevant levels has already been performed, time is saved in orientating and then dissecting the specimen. Accuracy of dissection is also improved and each piece of tissue is a more manageable size for processing and analysis.

This technique may also have several surgical advantages when compared with the commonly practiced techniques e.g. with reducing in-vivo specimen manipulation, hence reducing the risk of inadvertent injury to important structures and tumour spillage.

Background

A neck dissection specimen when removed "en bloc" (radical neck dissection) and preserved in formalin may be unrecognisable when processed by the histopathology laboratory. Even when labelled or pinned on cork board (orientation plate), the boundaries of the levels of lymph nodes within the neck are surgical boundaries not easy to delineated in the resected specimen. Considering that up to 30% formalin-related post-excision shrinkage may occur, any labelling technique has to be able to withstand the vagaries of processing.

This is more so with the increasing use of the modified radical (selective) neck dissection were preservation of the internal jugular vein and the sternocleidomastiod (SCM) and functional neck dissection further increase the difficulty of orientating the specimen.

Correct and accurate analysis of the lymph nodes surgically excised in a head and neck cancer case is extremely important for the prognostic, diagnostic and treatment information it provides. In the situation of an occult primary, the level of lymph node metastasis will give a clue to the site of origin of disease. Also as increasing levels or more distant levels are affected by disease, so prognosis worsens [1,2].

In a study involving 20 cadaver neck dissections, a quantification of lymph nodes in selective neck dissection took place. The average number of lymph nodes removed for levels I–V was 24, with 13 for levels I–III and 19 for levels II–IV, when compared to other clinical reviews; Friedman et al. concluded that the number of lymph nodes removed in selective neck dissection should be comparable to that of the corresponding levels in radical neck dissection, provided that strict adherence to surgical boundaries is maintained [3].

We describe a technique of level-specific neck dissection in which each level of lymph nodes are dissected separately, and sent for histological analysis separately. This improves the accuracy of the resection as the boundaries of the levels are seen and used at surgery and not arbitrarily taken in the lab. It also shortens the resection time.

Methods and Results

The patient is prepared under general anaesthesia in the supine position with the neck extended and turned to the opposite side. We utilise the modified McFee [4] incision as it provides a more acceptable cosmetic scar and avoids the trifurcation scar, which in the situation of wound breakdown risks an exposed carotid artery. Sub-platysmal flaps are raised taking care to preserve the greater auricular and marginal mandibular nerves. We have no standard order of dissection other than as a rule we will dissect the

level containing the enlarged lymph nodes early to assess operability and necessitate frozen section analysis if indicated. If structures are fixed the dissection is carried out from an area of normality towards disease. We try to ensure dissection is carried out within cervical fascial compartments retaining the barriers to spread and easing dissection. The boundaries of cervical lymph node levels are surgical anatomical boundaries found at operation are shown in Table 1, also see Figure 1.

When dissected each level is excised between lymph nodes groups (sutures may be used to indicate superior and anterior, occasionally ink is used to mark areas of particular interest) and put into a separate pot of formalin taking care to avoid rupture of any obvious pathological nodes (Figures 2). This makes for an easier dissection as the surgeon progresses, as a larger more cumbersome specimen (Figure 3) is avoided and manipulation of involved nodes is actually reduced with a reduced risk of tumour spillage. We perform this type of dissection as a part of our routine clinical practice and have done so for the past 5 years, we have analysed over 200 neck dissection specimens in this time. The neck dissection specimen is divided in theatre by surgeons into the appropriate levels and the seperate pieces are placed in labelled pots containing 10% buffered formalin. This method is more accurate due to the initial division of the tissue by the surgeon and the lymph node yield is higher, allowing more nodes to be assessed for metastases.

In the laboratory the Pathologist cuts the tissue from each pot into pieces that will fit into the cassettes used routinely for histological processing into paraffin wax blocks. Often one tissue piece is bisected and processed in two blocks. This means one lymph node may cut in half and each half processed in a separate block. The block details are recorded so that one lymph node is not counted twice.

Table I: Surgical Levels of the head & Neck

Level I	Lower border of the body of the mandible superiorly, posterior belly of the diagastric muscle posteriorly, hyoid bone inferiorly and the midline medially
Level II	Base of skull superiorly, lateral limit of the sternohyoid muscle anteriorly, posterior border of the sternocleidomastoid muscle posteriorly, and level of the hyoid bone inferiorly
Level III	Level of the hyoid bone superiorly, lateral limit of the sternohyoid muscle anteriorly, the posterior border of sternocleidomastoid muscle posteriorly, and the omohyoid tendon inferiorly
Level IV	Omohyoid tendon superiorly, lateral limit of the sternohyoid muscle anteriorly, posterior border of the sternocleidomastoid muscle posteriorly, and clavicle inferiorly
Level V	Posterior border of sternocleidomastoid muscle anteriorly, anterior border of the trapezius muscle posteriorly, and clavicle inferiorly

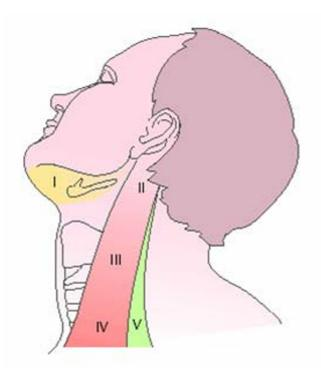

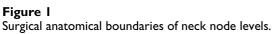

Individual lymph nodes are not separated out from surrounding connective tissue but are identified at microscopy. Usually all of the tissue is processed from levels 3-5 however, salivary gland tissue often present in levels 1 & 2 tissue may be dissected and sampled and not all processed. Fibro-fatty tissue which often contains lymph nodes is all processed where possible. Sections 3-4 microns thick are cut from the paraffin blocks and usually one section per tissue block processed on a slide. Where the tissue blocks are small, more that one section may be present on a slide. Serial sections at different levels through the block are not routinely requested as this workload would not be sustainable in the routine laboratory. The sections are stained with haematoxylin and eosin. Immunostains for cytokeratin to detect micrometastases are not routinely requested.

Discussion

The surgeon's responsibility does not end with just taking the excision specimen. A council of perfection would suggest that even before surgery a sampling strategy would be discussed with the pathologist including the location and possibility of any difficult areas and likely positive margins. The caveat is that further information may become available at surgery that may modify this strategy. Thus allowing adequate and appropriate resource allocation e.g. frozen section facility...etc.

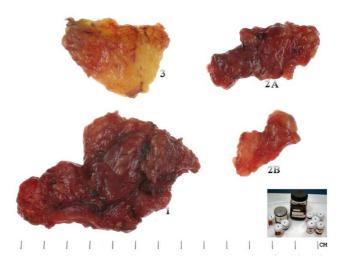

Figure 2

Showing separated left supra-omohyoid neck dissection specimen per level, (left levels 1, 2A, 2B and 3). The inset shows the separate pathology pots for each neck level and each side in addition to the main specimen.

In mitigation of a selective neck dissection, Muzaffar K conducted a retrospective, 25-year, study involving patients with untreated head and neck cancer who had squamous cell carcinoma (SCC) metastatic to cervical lymph nodes on histological examination and were treated with a selective, modified, or radical neck dissection. Evidence of recurrence was 3.3% in the selective neck dissection group and 5.2% in the radical and modified neck dissection group. Disease-free (2-year survival) was 80% in the selective neck dissection group and 64% in the radical and modified neck dissection group [5].

However, advanced nodal involvement can sometimes justify a more aggressive resection technique. Schiff et al. concluded that a selective neck dissection may be sufficient for many N+ patients with SCC, but some patients with extensive nodal disease may benefit from more aggressive treatment of the neck [6].

Jaehne et al. evaluated whether intra-operative macroscopic inspection of the sternocleidomastoid muscle in regard to tumour infiltration is sufficient to decide about muscle resection and whether there are prognostic differences between patients undergoing radical versus modified radical (selective) neck dissection. In a study involving 337 patients, they concluded that intraoperative inspection of the SCM constitutes a valid parameter for deciding whether tumour infiltration is present or not and there were no statistically significant prognostic differences (2-year, 5-year and 10-year-survival) between stage III and IV patients with oral cavity, oropharyngeal,

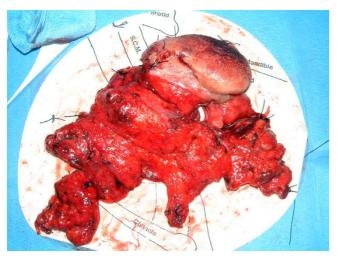

Figure 3

A Modified radical neck dissection specimen. This is a typical example of our previous method of 'en-bloc' resections whereby the tongue/floor of mouth and neck are taken in continuity. The resection has been secured onto a standard neck landmark diagram. Although appearing impressive and attempting to 'help' the pathologist much important data is lost. The bulkiness of the tumour in three dimensions seems to overspill in areas. Also manipulation of the entire specimen during each stage of the excision may easily have shed potential viable tumour cells. Taken objectively and in light of modern molecular biological knowledge many areas of potentially positive resection margins **have not** been sampled. The specimen in contact with areas of concern e.g. mandible, deep resection margins should have be stained.

hypopharyngeal and laryngeal carcinomas treated by either radical or selective neck dissection [7].

We have already discussed the erroneous assumption of the superiority of the naked eye "en-bloc" dissection over "selective" dissection between the nodes groups without node rupture [2]. This is due in part upon the "en-bloc" enthusiasts mis-appreciation of true microscopic disease spread (via microlymphatics) and the tendency for many resections to reflect surgical ease or expediance despite their scope or duration [2]. By answering this basic criticism of "selective" neck dissection we logically extend this rationale to histopathological sampling.

The problem we aim to resolve is that of perioperative coregistration of pathology with anatomy. Unfortunately, the classification of cervical lymph node levels also differ from those suggested by pre-operative radiological imaging, however this accuracy is related to neck level being imaged. This also has important implications for the anatomico-pathological accuracy of radiologically directed biopsy (Fine Needle Aspiration and if oncologically justified core biopsy). Since this may lead to errors in the preoperative planning of the correct selective neck dissection carried out by the surgeon with consequent increase in locoregional recurrence or residual disease.

The presence of cervical nodal metastatses in head and neck cancer and the increasing number of levels involved worsens the prognosis [1]. Determining the degree of nodal spread is important in firstly eradicating the disease and secondly in the decision regarding the use of postoperative treatment e.g. radiotherapy. With new techniques of delivery of radiotherapy such as intensity modulated radiotherapy [8], in which a radical treatment dose can be selectively applied to the involved nodal level, uninvolved levels and normal tissues can be spared reducing the associated morbidity of radical radiotherapy. It is imperative that there is accurate and reproducible co-registration of disease and in situ lymph node level. This is important considering the surgically directed brachytherapy treatment range (~1 cm) which spares more distant tissues from radiation toxicity. This ensures better dose delivery and may account for some of the variations in survival rates.

Bhattacharyya N found that the modified radical neck dissection and functional neck dissection, when compared with radical neck dissection, do not compromise the quantity of cervical nodes excised [9].

Accurate histological analysis of the resected specimen is therefore mandatory in managing these patients. Labelling techniques of neck dissection specimens have been described previously [10,11], which can aid the histopathologist. However, we feel that our technique provides several advantages for the histo-pathologist as well as the surgeon. As the dissection of the specimen into the relevant levels has already been performed, time is saved in orientating and then dissecting the specimen. Accuracy of dissection is also improved and each piece of tissue is a more manageable size for processing and analysis.

Conclusion

This technique may have several surgical advantages when compared with the commonly practiced techniques. In a comprehensive neck dissection in which preservation of both the accessory nerve and internal jugular vein are goals, both of these structures are skeletonised and in doing this with a bulky cumbersome specimen which needs constant manipulation, there is increased risk of inadvertent injury to these structures and tumour spillage.

Furthermore, as illustrated in Figure 3 the actual threedimensional bulk of the tumour cannot be encompassed by the standard two dimensional anatomical template upon which the neck dissection is secured. It is again the responsibility of the operating surgeon to take the knife and define the exact surgical borders of neck dissection levels rather than merely indicating a proxy.

Competing interests

The author(s) declare that they have no competing interests.

Authors' contributions

TU, WJ, SN, SS, HS, CF, AS: designed the study, carried out the literature research, clinical study and manuscript preparation.

PC, PR, CH, DH, AW: contributed to conception and design, carried out the manuscript editing and manuscript review.

All authors read and approved the final manuscript.

References

- Kowalski LP, Bagietto R, Lara JR, Santos RL, Silva JF Jr, Magrin J: Prognostic significance of the distribution of neck node metastasis from oral carcinoma. Head Neck 2000, 22(3):207-14.
- Upile T, Fisher C, Jerjes W, El Maaytah M, Searle A, Archer D, Michael's L, Rhys-Evans P, Hopper C, Howard D, Wright A: **The** 2. uncertainty of the surgical margin in the treatment of head and neck cancer. Oral Oncol 2007, 43(4):321-326.
- Friedman M, Lim JW, Dickey W, Tanyeri H, Kirshenbaum GL, Phadke 3 DM, Caldarelli D: Quantification of lymph nodes in selective neck dissection. Laryngoscope 1999, 109(3):368-70.
- Shaw H: A modification of the Mac Fee incisions for neck dis-4. section. | Laryngol Otol 1988, 102:1124-1126
- Muzaffar K: Therapeutic selective neck dissection: a 25-year 5. review. Laryngoscope 2003, 113(9):1460-5.
- 6. Schiff BA, Roberts DB, El-Naggar A, Garden AS, Myers JN: Selective vs modified radical neck dissection and postoperative radiotherapy vs observation in the treatment of squamous cell carcinoma of the oral tongue. Arch Otolaryngol Head Neck Surg 2005, 131(10):874-8.
- 7. Jaehne M, Ussmuller J, Kehrl W: Resection of the sternocleidomastoid muscle during radical neck dissection. Eur Arch Otorhinolaryngol 2001, 258(4):192-7.
- Nutting C, Dearnaley DP, Webb S: Intensity modulated radiation 8 therapy: a clinical review. Br J Radiol 2000, 73:459-469
- Bhattacharyya N: The effects of more conservative neck dissec-9. tions and radiotherapy on nodal yields from the neck. Arch Otolaryngol Head Neck Surg 1998, **124(4)**:412-6. 10. Rhys-Evans PH, Morgan D, Smallman L: **Preservation of neck dis-**
- section for histological study. J Laryngol Otol 1987, 101:823-827.
- Winter SC, Corbridge R, Shah K, Millard P, Cox GJ: Orientation and labelling: use of an acetate sheet to label tumour resection specimens. Ann R Coll Surg Eng 2003, 85:62-3.

Pre-publication history

The pre-publication history for this paper can be accessed here:

http://www.biomedcentral.com/1471-2482/7/21/prepub

