CASE REPORT Open Access



Alimentary tract obstruction attributed to use of barbed suture for double tract reconstruction after robot-assisted proximal gastrectomy: a case report

Daisuke Fujimoto*

, Keizo Taniguchi, Fumihiko Miura and Hirotoshi Kobayashi

Abstract

Background: Anastomotic stenosis following esophagojejunostomy reconstruction by the overlap method with absorbable barbed sutures occurs only rarely in patients who have undergone laparoscopic surgery. We report anastomotic stenosis by the overlap method that we attributed to the lack of tactile sensation during robot-assisted surgery.

Case presentation: An 83-year-old man underwent robot-assisted laparoscopic proximal gastrectomy and lymph node dissection at our hospital for treatment of gastric cancer. Double tract reconstruction followed with side-to-side esophagojejunostomy (overlap method) performed with an endoscopic linear stapler. On completion of the anastomosis, the enterotomy was closed under robotic assistance with absorbable barbed suture. Once solid foods were introduced, the patient had difficulty swallowing and felt as though his digestive tract was stopped up. When upper gastrointestinal endoscopy was performed, we found the anastomotic lumen to be coated with food residue. After rinsing off the residue with water, we could see barbed suture protruding into the anastomotic lumen that had become entangled upon itself, which explained how the food residue had accumulated. We cut the entangled suture under endoscopic visualization using a loop cutter.

Conclusion: This case highlights a stricture caused by insufficiently tensioning barbed suture, which subsequently protruded into the anastomotic lumen and became entangled upon itself. We believe this occurrence was associated with the lack of tactile sensation in robot-assisted surgery.

Keywords: Barbed suture, Overlap method, Robot-assisted surgery, Tactile sensation

Background

Esophagojejunostomy reconstruction by the overlap method is commonly performed in laparoscopic proximal or total gastrectomy, and enterotomy closure is often performed using absorbable barbed suture. Reported cases of stenosis are extremely rare [1–5]. Absorbable

barbed suture with microwings and a terminal ring is intended to pass through the tissue in one direction to secure the tissues without knot-tying, thus ensuring that suture loosening does not occur. The safety of barbed suture was shown in a series of patients who underwent enteroanastomosis; the suture retains about 50% tensile strength after 21 days, and complete absorption occurs within 180 days [6]. Only a single case of predischarge anastomotic stenosis has been reported in association with esophagojejunostomy construction by the overlap method and use of absorbable barbed suture, and the

*Correspondence: rui5218@gmail.com Department of Surgery, Teikyo University Hospital Mizunokuchi, 5-1-1 Futako, Takatsu-ku, Kawasaki City, Kanagawa 213-8507, Japan



© The Author(s) 2021. **Open Access** This article is licensed under a Creative Commons Attribution 4.0 International License, which permits use, sharing, adaptation, distribution and reproduction in any medium or format, as long as you give appropriate credit to the original author(s) and the source, provide a link to the Creative Commons licence, and indicate if changes were made. The images or other third partial in this article are included in the article's Creative Commons licence, unless indicated otherwise in a credit line to the material. If material is not included in the article's Creative Commons licence and your intended use is not permitted by statutory regulation or exceeds the permitted use, you will need to obtain permission directly from the copyright holder. To view a copy of this licence, visit http://creativecommons.org/licenses/by/4.0/. The Creative Commons Public Domain Dedication waiver (http://creativecommons.org/publicdomain/zero/1.0/) applies to the data made available in this article, unless otherwise stated in a credit line to the data.

Fujimoto *et al. BMC Surgery* (2021) 21:406 Page 2 of 3

stenosis improved without balloon dilation [3]. Here, we highlight our patient with anastomotic stenosis in whom the stricture was caused by not sufficiently pulling on the barbed suture, which subsequently protruded into the anastomotic lumen and entangled upon itself, due to the lack of tactile sensation in robot-assisted surgery.

Case presentation

An 83-year-old man underwent radical gastrectomy at our hospital for treatment of gastric cancer. Because the tumor was located just below the gastric cardia and clinical staged as cT2N0M0 and stage I according to the American Joint Committee on Cancer 8th edition, robot-assisted laparoscopic proximal gastrectomy and lymph node dissection were performed. Double-tract reconstruction followed, with side-toside esophagojejunostomy (overlap method) performed with an endoscopic linear stapler [1]. On completion of the anastomosis, the enterotomy was closed under robot assistance in a full-thickness layer with absorbable barbed suture of 15 cm in length. The patient's early postoperative course was good, and he had no trouble ingesting fluids or a liquid diet. However, once solid foods were introduced, he had difficulty swallowing and felt as though his digestive tract was stopped up. This reaction persisted, and the clear liquid diet was resumed. Two weeks after the gastrectomy, upper gastrointestinal endoscopy was performed to confirm alimentary tract continuity. We found the anastomotic lumen to be coated with food residue (Fig. 1). After we rinsed off the residue with water, we could see barbed suture protruding into the anastomotic lumen that was entangled upon itself, thus explaining how the food residue had accumulated (Fig. 2).

Under endoscopic visualization, we cut the entangled suture using a loop cutter (Fig. 3). Over the next couple of days, the patient's intake of solids increased normally, and he was discharged 3 days after the endoscopic treatment. He has had no particular symptoms such as dysphagia.

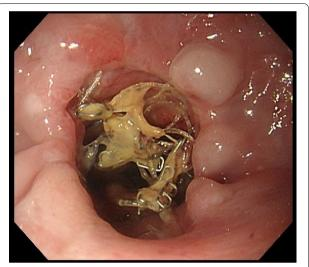

Fig. 2 When the residue was rinsed away, barbed suture protruding into the anastomotic lumen came into view

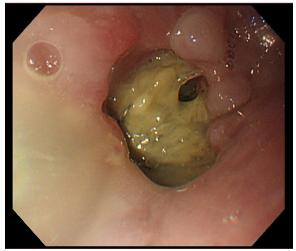

Fig. 1 Upper endoscopic examination performed 2 weeks after the surgery revealed obstruction at the site of esophagojejunal anastomosis due to food residue

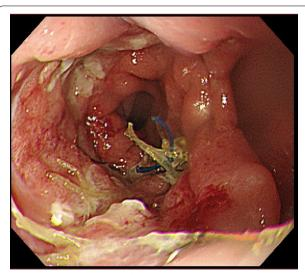

Fig. 3 The protruding barbed suture was cut to secure the suture in place

Fujimoto et al. BMC Surgery (2021) 21:406 Page 3 of 3

Discussion and conclusion

Anastomotic stenosis following overlap reconstruction occurs only rarely in patients who have undergone laparoscopic surgery [1–5]. The stricture in our robotassisted surgical case was caused by protrusion of the barbed suture into the anastomotic lumen and subsequent entanglement, an occurrence that might have been due in part to the lack of tactile sensation experienced during the robot-assisted surgery.

Robot-assisted surgery has not only restored the surgeon's natural 3-dimensional vision but has also improved the surgeon's skills by allowing fluid movements while eliminating the inevitable tremors and shaking of the surgeon's hand and permitting increased reproducibility of movements [7, 8]. Additionally, the articulation of the robotic arms during instrument use imitates that of the wrist, thus making triangulation in confined spaces more realistic and intracorporeal suturing almost a natural task [9]. However, the main limitation of robotic technology even today is the loss of tactile sensation and feedback [10], which can potentially result in collateral injury and unexpected complications [10]. There are few reports of cases of predischarge anastomotic stenosis by the overlap method (1-5). Tactile sensation is present in laparoscopic surgery, although it is reduced compared to that in open surgery. However, tactile sensation is absent in robotic surgery, and thus, the surgeon adjusts the power applied to pulling on sutures using visual information alone. We think that this case clearly suggests that visual information alone is insufficient. Although the surgeon determined that he had pulled on the suture with sufficient and appropriate power, in fact, the suture was not sufficiently tensioned, and it became entangled in the lumen of the anastomosis.

We believe that this case should cause surgeons to realize the importance of overcoming the lack of tactile sensation, which is the present situation in robot-assisted surgery.

Acknowledgements

Not applicable.

Authors' contributions

DF contributed to the conception and design and drafted the article; KT and FM acquired the data; HK critically revised the article. All authors read and approved the final manuscript.

Funding

No funding was received for this this publication.

Availability of data and materials

This patient data and clinical images adopted are contained in the medical files of Teikyo University Hospital, Mizonokuchi, Japan. All data generated or analyzed during this study are included in this published article. The datasets used during this study are available from the corresponding author on reasonable request.

Declarations

Ethics approval and consent to participate

This article was approved by committee ethics of Teikyo University.

Consent for publication

Written informed consent was obtained from the patient for publication of this case report and any accompanying images. A copy of the written consent is available for review by the editor-in-chief of this journal. The study's purpose was completely explained to the patient, and he was assured that his information would be kept confidential by the researchers.

Competing interests

The authors declare that they have no competing interests.

Received: 2 July 2021 Accepted: 18 November 2021 Published online: 29 November 2021

References

- Inaba K, Satoh S, Ishida Y, Taniguchi K, Isogaki J, Kanaya S, et al. Overlap method: novel intracorporeal esophagojejunostomy after laparoscopic total gastrectomy. J Am Coll Surg. 2010;211:e25–9.
- Ko CS, Gong CS, Kim BS, Kim SO, Kim HS. Overlap method versus functional method for esophagojejunal reconstruction using totally laparoscopic total gastrectomy. Surg Endosc. 2021;35:130–8.
- Morimoto M, Kitagami H, Hayakawa T, Tanaka M, Matsuo Y, Takeyama H.
 The overlap method is a safe and feasible for esophagojejunostomy after laparoscopic-assisted total gastrectomy. World J Surg Oncol. 2014;12:392.
- Kawamura H, Ohno Y, Ichikawa N, Yoshida T, Homma S, Takahashi M, et al. Anastomotic complications after laparoscopic total gastrectomy with esophagojejunostomy constructed by circular stapler (OrVilTM) versus linear stapler (overlap method). Surg Endosc. 2017;31:5175–82.
- Jeong O, Jung MR, Kang JH, Ryu SY. Reduced anastomotic complications with intracorporeal esophagojejunostomy using endoscopic linear staplers (overlap method) in laparoscopic total gastrectomy for gastric carcinoma. Surg Endosc. 2020;34:2313–20.
- Kim DJ, Kim W, Lee JH. Technical feasibility of enterotomy closure with knotless barbed suture material (V-Loc 180) in esophagojejunostomy using linear stapler during totally laparoscopic total gastrectomy for gastric cancer. J Invest Surg. 2017;30:260–4.
- Stylopoulos N, Rattner D. Robotics and ergonomics. Surg Clin North Am. 2003:83:1321–37.
- Vola M, Maureira P, Kassir R, Fuzellier JF, Campisi S, Doguet F, et al. Robotic total endoscopic sutureless aortic valve replacement: proof of concept for a future surgical setting. Int J Med Robot. 2016;12:370–4.
- Palep JH. Robotic assisted minimally invasive surgery. J Minim Access Surg. 2009;5:1–7.
- Zelhart M, Kaiser AM. Robotic versus laparoscopic versus open colorectal surgery: towards defining criteria to the right choice. Surg Endosc. 2018;32:24–38.

Publisher's Note

Springer Nature remains neutral with regard to jurisdictional claims in published maps and institutional affiliations.